

Università degli Studi di Padova Dipartimento di salute della donna e del bambino – SDB U.O.C. Clinica Ginecologica ed Ostetrica Scuola di Specializzazione in Ginecologia e Ostetricia Direttore Prof. Giovanni Battista Nardelli

# 20ft5fethevyear of MATERNO Cesarean scar pregnancy. HIFU and new perspectives

Dott. Emanuele Ancona

- 1: Zhai JF, Xu M, Zhang B, Gao JW, Chen N. Treatments of caesarean scar pregnancy and the corresponding results in ten years. Eur Rev Med Pharmacol Sci. **2015** Jul;19(14):2523-7.
- 2: Api M, Boza A, Gorgen H, Api O. Should cesarean scar defect be treated laparoscopically? A case report and review of literature. J Minim Invasive Gynecol. **2015** Jun 26. pii: S1553-4650(15)00501-4.
- 3: Riaz RM, Williams TR, Craig BM, Myers DT. Cesarean scar ectopic pregnancy: imaging features, current treatment options, and clinical outcomes. Abdom Imaging. **2015** Jun 13.
- 4: Cheung VY. Reply to Letter to the Editor: Methotrexate Treatment for Cesarean Scar Ectopic Pregnancy: Learning Lessons. J Minim Invasive Gynecol. **2015** May 16
- 5: Shokeir T. Methotrexate Treatment for Cesarean Scar Ectopic Pregnancy: Learning Lessons. J Minim Invasive Gynecol. **2015** May 16.
- 6: Ng BK, Lim PS, Ahmad S, Kampan NC, Abdul Karim AK, Omar MH. Cesarean scar pregnancy: What can we offer? Taiwan J Obstet Gynecol. **2015** Apr;54(2):208-10.
- 7: Zhu X, Deng X, Wan Y, Xiao S, Huang J, Zhang L, Xue M. High-intensity focused ultrasound combined with suction curettage for the treatment of cesarean scar pregnancy. Medicine (Baltimore). **2015** May;94(18):e854.
- 8: Qian ZD, Huang LL, Zhu XM. Curettage or operative hysteroscopy in the treatment of cesarean scar pregnancy. Arch Gynecol Obstet. **2015** May 3.
- 9: Huang Y, Li Y, Xi R, Chen Z, Ying D, Li Z, Yang Y. An application of uterine artery chemoembolization in treating cesarean scar pregnancy. Int J Clin Exp Med. **2015** Feb 15;8(2):2570-7
- 10: Polat I, Ekiz A, Acar DK, Kaya B, Ozkose B, Ozdemir C, Talay H, Gedikbasi A. Suction curettage as first line treatment in cases with cesarean scar pregnancy: feasibility and effectiveness in early pregnancy. J Matern Fetal Neonatal Med. **2015** Apr 21:1-6.

- 11: Cheung VY. Local Methotrexate Injection as the First-line Treatment for Cesarean Scar Pregnancy: Review of the Literature. J Minim Invasive Gynecol. **2015** Jul-Aug;22(5):753-8.
- 12: Timor-Tritsch IE, Khatib N, Monteagudo A, Ramos J, Berg R, Kovács S. Cesarean scar pregnancies: experience of 60 cases. J Ultrasound Med. 2015 Apr;34(4):601-10.
- 13: Michaels AY, Washburn EE, Pocius KD, Benson CB, Doubilet PM, Carusi DA. Outcome of cesarean scar pregnancies diagnosed sonographically in the first trimester. J Ultrasound Med. **2015** Apr;34(4):595-9.
- 14: Huanxiao Z, Shuqin C, Hongye J, Hongzhe X, Gang N, Chengkang X, Xiaoming G, Shuzhong Y. Transvaginal hysterotomy for cesarean scar pregnancy in 40 consecutive cases. Gynecol Surg. **2015**;12(1):45-51. Epub 2014 Oct 22.
- 15: Luo J, Ren X, Yu T. Efficacy of extracorporeal ultrasound-guided high intensity focused ultrasound: An evaluation based on controlled trials in China. Int J Radiat Biol. **2015** Jun;91(6):480-5.
- 16: Peng P, Gui T, Liu X, Chen W, Liu Z. Comparative efficacy and safety of local and systemic methotrexate injection in cesarean scar pregnancy. Ther Clin Risk Manag. **2015** Jan 27;11:137-42.
- 17: Peng M, Li L, Ding Y, Yu L, Deng Y, Zheng J, Wang L, Wu X, Zhang H. Exploration of the successful treatment algorithms used in 23 cases of early live cesarean scar pregnancy. Gynecol Obstet Invest. **2015**;79(2):139-44.
- 18: Wang YL, Weng SS, Huang WC, Su TH. Laparoscopic management of ectopic pregnancies in unusual locations. Taiwan J Obstet Gynecol. **2014** Dec;53(4):466-70.
- 19: Siedhoff MT, Schiff LD, Moulder JK, Toubia T, Ivester T. Robotic-assisted laparoscopic removal of cesarean scar ectopic and hysterotomy revision. Am J Obstet Gynecol. **2015** May;212(5):681.e1-4
- 20: Wu X, Xue X, Wu X, Lin R, Yuan Y, Wang Q, Xu C, He Y, Hu W. Combined laparoscopy and hysteroscopy vs. uterine curettage in the uterine artery embolization-based management of cesarean scar pregnancy: a cohort study. Int J Clin Exp Med. **2014** Sep 15;7(9):2793-803.

- 21: He Y, Wu X, Zhu Q, Wu X, Feng L, Wu X, Zhao A, Di W. Combined laparoscopy and hysteroscopy vs. uterine curettage in the uterine artery embolization-based management of cesarean scar pregnancy: a retrospective cohort study. BMC Womens Health. **2014** Sep 24;14:116.
- 22: Li YR, Xiao SS, Wan YJ, Xue M. Analysis of the efficacy of three treatment options for cesarean scar pregnancy management. J Obstet Gynaecol Res. **2014** Nov;40(11):2146-51.
- 23: OuYang Z, Yin Q, Xu Y, Ma Y, Zhang Q, Yu Y. Heterotopic cesarean scar pregnancy: diagnosis, treatment, and prognosis. J Ultrasound Med. 2014 Sep;33(9):1533-7
- 24: Huang Q, Zhang M, Zhai RY. Comparison of gadolinium-enhanced magnetic resonance imaging with ultrasound in evaluation of cesarean scar pregnancy. J Obstet Gynaecol Res. **2014** Jul;40(7):1890-3.
- 25: Huang Q, Zhang M, Zhai RY. The use of contrast-enhanced magnetic resonance imaging to diagnose cesarean scar pregnancies. Int J Gynaecol Obstet. **2014** Nov;127(2):144-6.
- 26: Kutuk MS, Uysal G, Dolanbay M, Ozgun MT. Successful medical treatment of cesarean scar ectopic pregnancies with systemic multidose methotrexate: single-center experience. J Obstet Gynaecol Res. **2014** Jun;40(6):1700-6.
- 27: Qian ZD, Guo QY, Huang LL. Identifying risk factors for recurrent cesarean scar pregnancy: a case-control study. Fertil Steril. **2014** Jul;102(1):129-134.e1.
- 28: Xiao J, Zhang S, Wang F, Wang Y, Shi Z, Zhou X, Zhou J, Huang J. Cesarean scar pregnancy: noninvasive and effective treatment with high-intensity focused ultrasound. Am J Obstet Gynecol. **2014** Oct;211(4):356.e1-7.
- 29: Huang L, Du Y, Zhao C. High-intensity focused ultrasound combined with dilatation and curettage for Cesarean scar pregnancy. Ultrasound Obstet Gynecol. **2014** Jan;43(1):98-101.
- 30: Timor-Tritsch IE, Monteagudo A, Santos R, Tsymbal T, Pineda G, Arslan AA. The diagnosis, treatment, and follow-up of cesarean scar pregnancy. Am J Obstet Gynecol. **2012** Jul;207(1):44.e1-13.

Cesarean section ectopic pregnancy (CSEP occurs when an early pregnancy (blastocyst) implants on myometrial tissue from an existing cesarean section scar.

If unrecognized and allowed to develop and grow devastating complications:

- Placental abnormalities (accreta)
- Catastrophic life-threatening maternal hemorrhage
- Uterine rupture



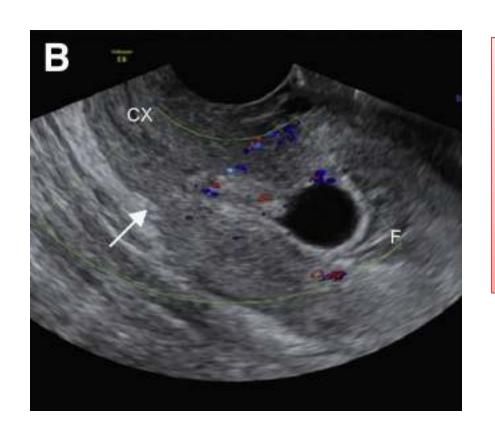

## Type I

Implantation of a gestational sac in the existing scar with growth toward the uterine cavity.

#### **Case Report**

## Ectopic Pregnancy within a Cesarean Scar Resulting In Live Birth: A Case Report

Firoozeh Ahmadi MD•1, Deena Moinian MSc1, Parichehr Pooransari MD1, Zohreh Rashidi BSc1, Hadieh Haghighi BSc1

At 38 weeks, the baby was safely delivered during a three-hour long cesarean section operation. A placenta previa and 30 % placenta accrete was observed. After delivery, the placenta was stuck to the lower segment which caused bleeding. Despite the efforts made to control the bleeding, a hysterectomy was performed. The fully extracted placenta was transferred to the pathology laboratory for further study. The patient had an uneventful postoperative recovery and was discharged from the hospital on postoperative day 3.

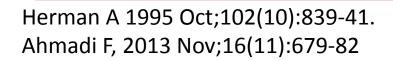

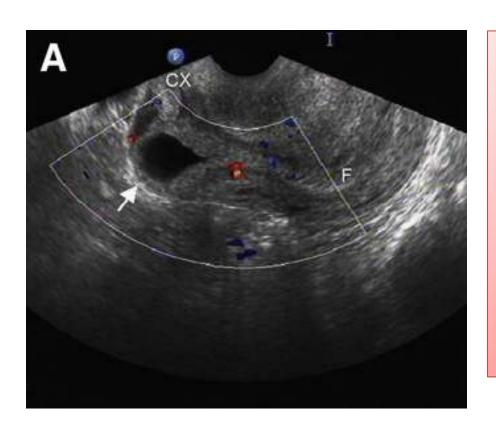

## Type II

Deep implantation into the scar defect with growth towards the myometrium, the uterine serosal layer and the bladder

High risk of uterine rupture and uncontrolled hemorrhage

## Incidence

1:2,216

6.1% of ectopic pregnancies



Increased rate of cesarean delivery (50% in China)

Transvaginal color Doppler sonography diagnosis

## **Risk factors**

- Cesarean delivery history in rural community hospitals (China)
- Earlier cesarean scar pregnancy
- Repeated cesarean scar pregnancies
- Earlier surgeries (cesarean delivery or Myomectomy)
- •Brief interval between the surgery and subsequent conception.

### Timing of previous cesarean section

•Elective cesarean section: Isthmic scar and reduced risk of vescical adherences

•Cesarean section during labour/dilatative phase: cervical/low scar with high risk

of adherences

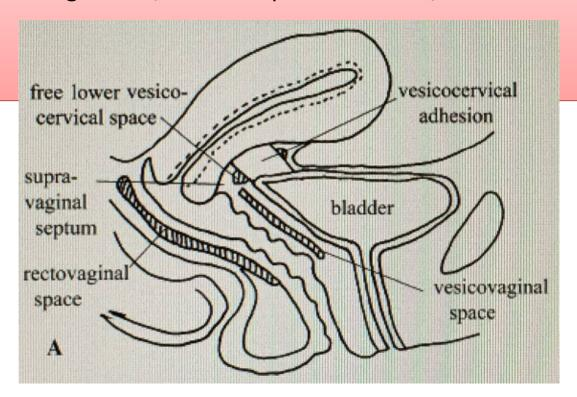

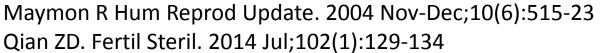

Rotas MA. Obstet Gynecol. 2006 Jun;107(6):1373-81

## **Etiology**

Invasion of the myometrium through a microscopic tract that develops from the trauma of earlier uterine surgery, such as curettage, CS, or myomectomy.



- Scar has a deleterious effect on decidualization
- •The scar surface is increased after repeated cesarean sections and the anterioruterine wall may be deficient because of poor vascularity, fibrosis, and impaired healing

## **Symptoms**

- Vaginal bleeding
- Spotting
- Pain or cramping
- Asymptomatic
- Occasional finding during gestational age scanning

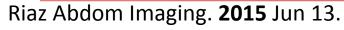

- 1. Endometrial and endocervical canal devoid of a pregnancy
- 2. Placenta/gestational sac embedded in the hysterotomy scar
- 3. Triangular gestational sac that fills the niche of the scar
- 4. A thin (1–3 mm) or absent myometrial layer between the gestational sac and bladder
- 5. Embryonic/fetal pole with or without heart activity;
- 6. Prominent and at times rich vascular pattern at or in the area of a cesarean delivery scar
- 7. All of the above in the presence of positive human chorionic gonadotropin (hCG) levels.

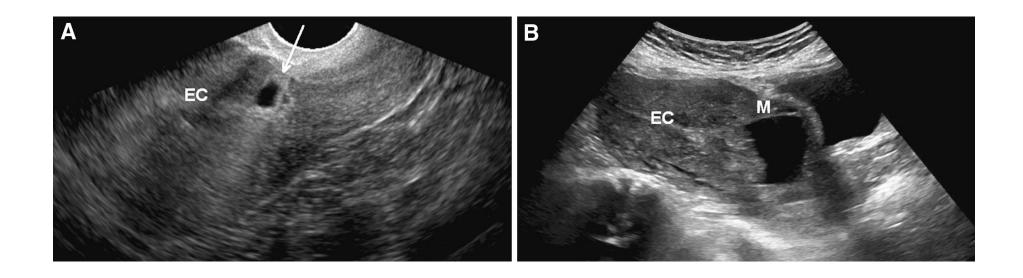

The gestational sac is implanted on the cesarean section scar (arrow) in the anterior LUS, with thinned myometrium (M) anteriorly and an empty endometrial cavity (EC).

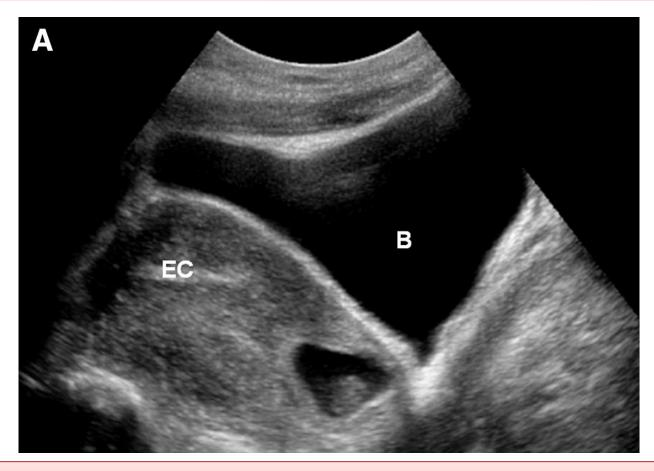

Eccentrically located gestational sac in the LUS in close proximity to the bladder, causing a bulge in the uterine contour at the scar

Riaz Abdom Imaging. **2015** Jun 13.

Timor-Tritsch J Ultrasound Med. 2015 Apr;34(4):601-10.

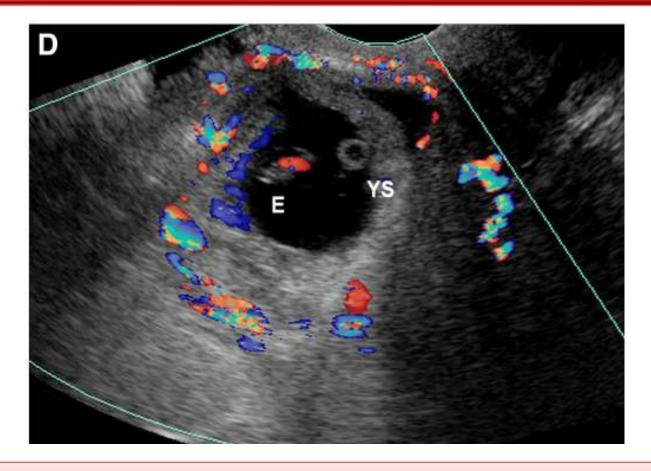

A yolk sac and embryo are seen with significant Doppler flow

Riaz Abdom Imaging. **2015** Jun 13.

Timor-Tritsch J Ultrasound Med. 2015 Apr;34(4):601-10.

## Placental invasion

- Partial invasion into the myometrium (placenta accreta)
- Complete invasion of the myometrium (placenta increta)
- Extension through the myometrium (placenta percreta)

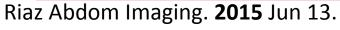

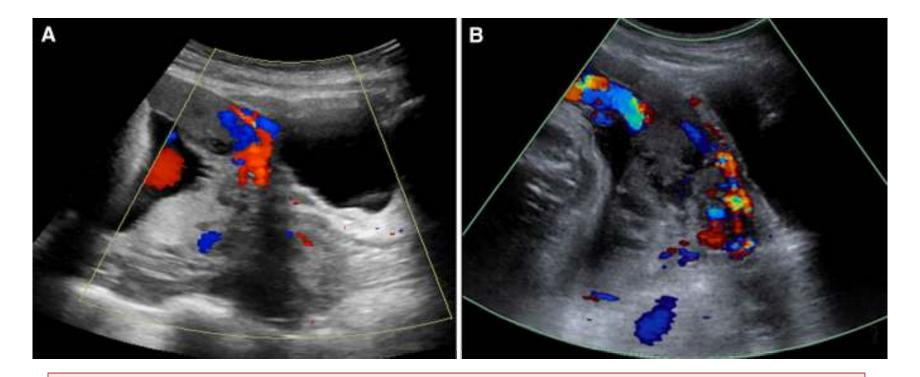

- •Loss of the normal myometrial **placental interface** with increased or focal loss of Doppler color flow
- Vascularized lacunae within the placenta, and outward bulging of the uterine contour.
- Loss of the bladder wall reflector and the presence of placental tissue or vessels within the urinary bladder



#### Ultrasound criteria for diagnosis were as follows:

#### Greyscale:

- loss of the retroplacental sonolucent zone
- irregular retroplacental sonolucent zone
- thinning or disruption of the hyperechoic serosa-bladder interface
- presence of focal exophytic masses invading the urinary bladder
- abnormal placental lacunae.

#### Colour Doppler:

- diffuse or focal lacunar flow
- vascular lakes with turbulent flow (peak systolic velocity over 15 cm/s)
- hypervascularity of serosa-bladder interface
- markedly dilated vessels over peripheral subplacental zone.

#### Three-dimensional power Doppler:

- numerous coherent vessels involving the whole uterine serosa-bladder junction (basal view)
- hypervascularity (lateral view)
- inseparable cotyledonal and intervillous circulations, chaotic branching, detour vessels (lateral view).

Placenta Praevia, Placenta Praevia Accreta and Vasa Praevia: Diagnosis and Management



Placenta Praevia, Placenta Praevia Accreta and Vasa Praevia: Diagnosis and Management

The main MRI features of placenta accreta include:74

- uterine bulging
- heterogeneous signal intensity within the placenta
- dark intraplacental bands on T2-weighted imaging.

## **MRI**

- Confirm the ectopic location of the gestational sac
- •Evaluate placentation (determine position relative to adjacent structures).

MR findings of early CSEP are similar to ultrasound

- •Implantation of the gestation on the cesarean section scar
- Myometrial defect
- Empty endometrial cavity and endocervical canal



## Placenta accreta MRI findings

- Dark, irregular <u>intraplacental bands</u> on T2-weighted sequences
- Thinning or loss of the subplacental myometrium
- Abnormal vessels
- Outward bulging of the uterine contour
- •Invasion of the anterior abdominal wall or urinary bladder



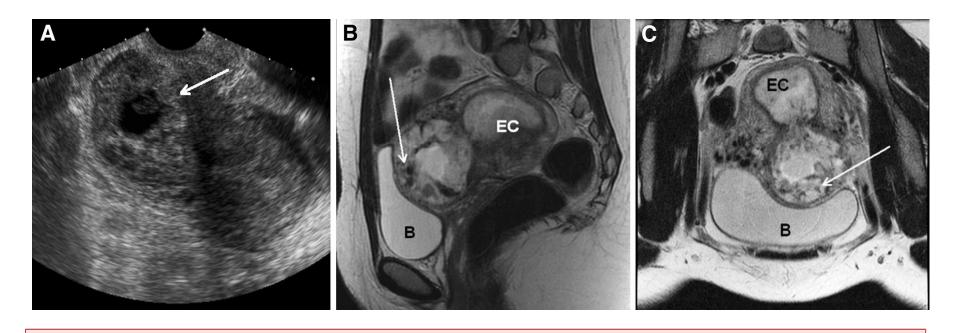

Empty endometrial cavity (EC), myometrial thinning and proximity of the trophoblastic tissue to the urinary bladder B.



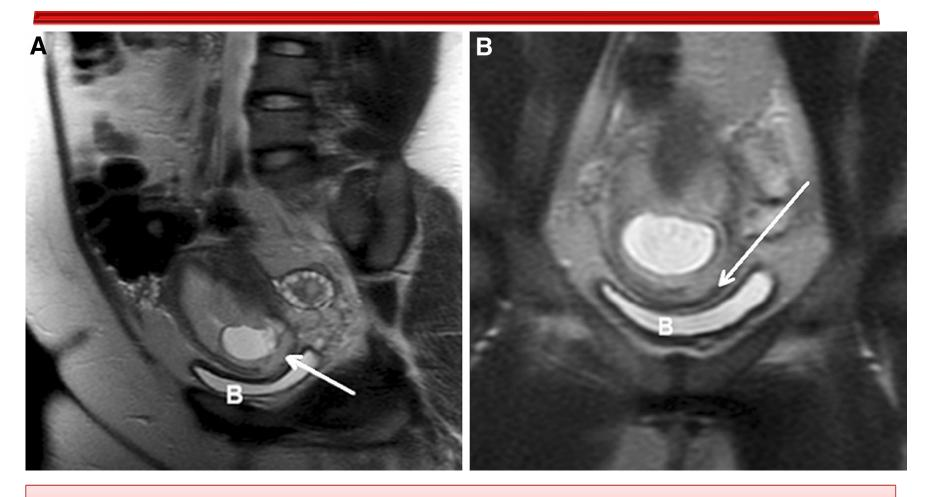

Bulging of the LUS contour and a focal absence of the myometrium anteriorly

Riaz Abdom Imaging. **2015** Jun 13.

Timor-Tritsch J Ultrasound Med. 2015 Apr;34(4):601-10.

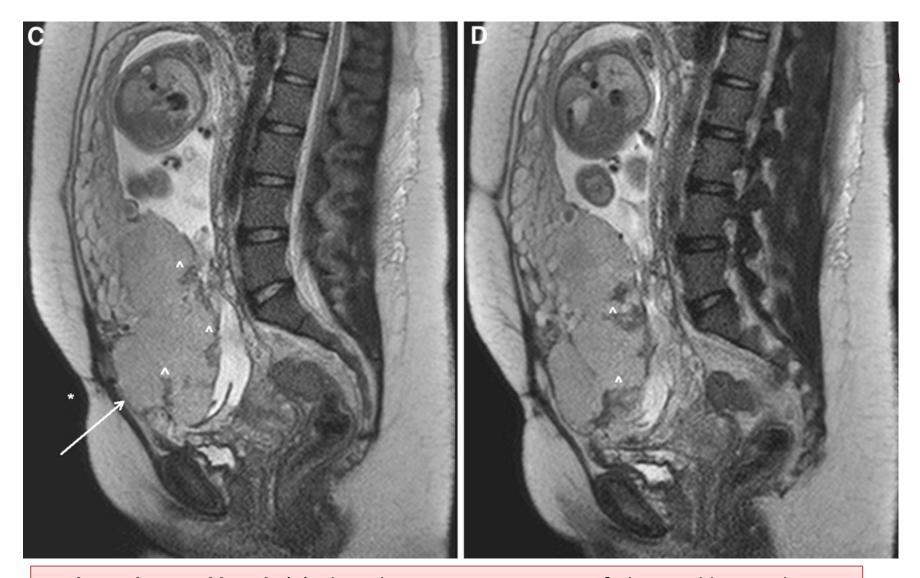

**Dark T2 placental bands** (^), thought to represent areas of placental hemorrhage and infarction.

Riaz Abdom Imaging. 2015 Jun 13.

Timor-Tritsch J Ultrasound Med. 2015 Apr;34(4):601-10.

## First trimester US differential diagnosis

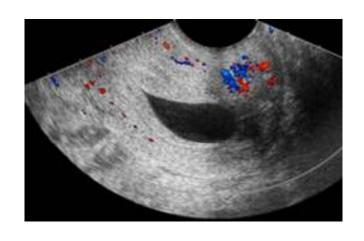

# Spontaneous abortion in progress:

gestational sac will be located in the endometrial canal and does not demonstrate the surrounding flow on color Doppler



## First trimester US differential diagnosis

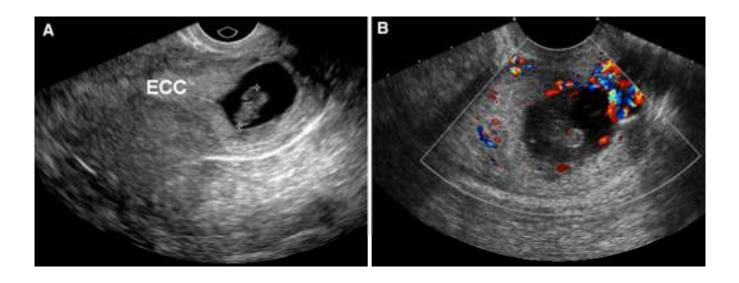

## **Cervical ectopic pregnancy:**

- •Sac will be located within the endocervical canal rather than within the anterior LUS.
- Myometrium remains intact
- Surrounding color flow



## First trimester US differential diagnosis

## Sliding organ sign

- •The sac position and shape will change on short-term follow-up imaging as the abortion progresses.
- Ability to move a failed pregnancy within the endometrial canal with transducer pressure

Both CSEP and cervical ectopic pregnancies frequently contain live embryos with cardiac activity while an abortion in progress will not.

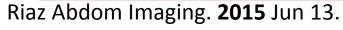

## TREATMENT



- Eliminate the embryo
- Decrease the risk of bleeding
- Preserve the uterus to maintain further fertility before the gestational sac rupture and hemorrhage

# Observational management

#### Not recommended

Complications increase as pregnancy progresses.

<u>Catastrophic life-threatening maternal hemorrhage</u>

Growth towards the uterine cavity has been documented sonographically (Cesarean section with hysterectomy)

The natural course of CSEP may be a spontaneous abortion even when carriage to term is desired.



## Methotrexate (MTX)

Methotrexate is an antimetabolite that binds to the catalytic site of dihydrofolate reductase, interrupting the synthesis of purine nucleotides and the amino acids serine and methionine, thus inhibiting DNA synthesis and repair and cell replication.

## Affects actively proliferating tissues

- Bone marrow
- Buccal and intestinal mucosa
- Respiratory epithelium
- Malignant cells
- Trophoblastic tissue.

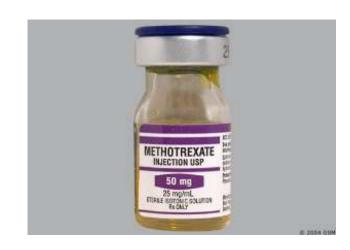

Hemodynamically stable patients



#### **Methotrexate Treatment Protocols**

#### Single-dose regimen:\*

Single dose MTX 50 mg/m2 IM day 1

Measure hCG level on posttreatment days 4 and 7 Check for 15% hCG decrease between days 4 and 7.

Then measure hCG level weekly until reaching the nonpregnant level.

If results are less than the expected 15% decrease, readminister MTX 50 mg/m<sup>2</sup> and repeat hCG measurement on days 4 and 7 after second dose. This can be repeated as necessary.

If, during follow-up, hCG levels plateau or increase, consider repeating MTX.

#### Two-dose regimen:

Administer 50 mg/m2 IM on day 0.

Repeat 50 mg/m<sup>2</sup> IM on day 4.

Measure hCG levels on days 4 and 7, and expect a 15% decrease between days 4 and 7.

If the decrease is greater than 15%, measure hCG levels weekly until reaching nonpregnant level.

If less than a 15% decrease in hCG levels, readminister MTX 50 mg/m<sup>2</sup> on days 7 and 11, measuring hCG levels.

(continued)

#### Methotrexate Treatment Protocols (continued)

#### Two-dose regimen: (continued)

If hCG levels decrease 15% between days 7 and 11, continue to monitor weekly until nonpregnant hCG levels are reached.

If the decrease is less than 15% between days 7 and 11, consider surgical treatment.

#### Fixed multidose regimen:

Administer MTX 1 mg/kg IM (on days 1, 3, 5, 7), alternate daily with folinic acid 0.1 mg/kg IM (on days 2, 4, 6, 8).

Measure hCG levels on MTX dose days and continue until hCG has decreased by 15% from its previous measurement.

The hCG level may increase initially above pretreatment value, but after 15% decrease, monitor hCG levels weekly until reaching the nonpregnant level.

If the hCG level plateaus or increases, consider repeating MTX using the regimen described.



## Mifepristone (RU-486) Misoprostol (Cytotec)

Can be used in conjunction to stimulate uterine contraction and help expel retained products of conception



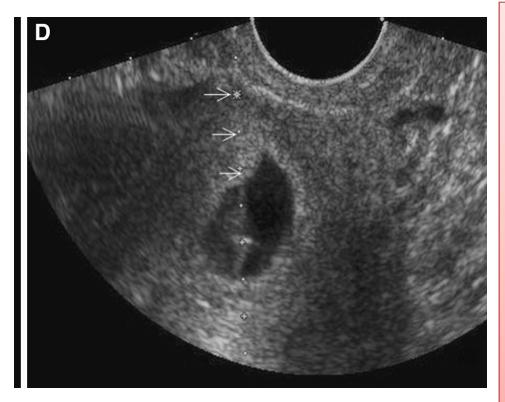

# Local methotrexate

- •Transabdominally or transvaginally
- •Amniotic sac is aspirated
- •(Potassium chloride)



Summary of case characteristi	es and outcom	es					
itudy, year	Number of cases	Patient age (yr)	Gestational age at treatment (yr)	HCG (IU/L)	Local methotre ate dosage	Success rate (1 dose, with additional doses)	Surgical intervention (n
Ko et al, 2014 [2]	10	34.9 ± 4.8 (26-41)	6.7 ± 1.6 (4.5-9.0)	50 666 (1962-139 653)	25-58.5 mg	80% (NA)	2
amaguchi et al, 2014 [4]	7	$31.7 \pm 4.3 (25-38)$	$7.5 \pm 1.2 (6.5-9.4)$	31 105 (10 957-95 707)	50 mg	71.4% (100%)	0
Cox et al, 2014 [5]	18	$33.7 \pm 3.4 (27-40)$	$6.2 \pm 1.0 (5.1 - 8.3)$	12 699.5 (2378-149 405)	25-50 mg/m <sup>2</sup>	61.1% (83.3%)	3
7in et al, 2014 [6]	22	28.5 ± 3.9 (NA)	9 ± 5.9 (NA)	40 154.2 ± 2249.2	50-80 mg	95.5% (NA)	1
leow et al, 2013 [7]	11	$33.8 \pm 4.1 (29-42)$	$6.3 \pm .7 (5.2-7.4)$	20 520 (1290-81 586)	50 mg	45.5% (100%)	0
ang et al, 2012 [8]	3	$36.7 \pm 6.1 (30-42)$	7.3 ± 1.2 (6-8)	63 352 (22 305-205 321)	50 mg	66.7% (NA)	1
rishman et al, 2012 [9]	1	27	6.4	32 673	50 mg/mL	100% (NA)	0
agore et al, 2010 [10]	1	38	7	11 546	20 mg	100% (NA)	0
Bij de Vaate et al, 2010 [3]	3	$35.0 \pm 3.6 (31-38)$	$6.5 \pm 1.2 (5.1-7.4)$	26 400 (14 000-40 000)	50-75 mg	66.7% (NA)	1
ascual et al, 2007 [11]	1.	38	First trimester	11 838	50 mg	100% (NA)	0
lasegawa et al, 2005 [12]	2*	32	10.5 ± 2.1 (9-12)	NA	NA	100% (NA)	0
Iwu et al, 2005 [13]	1	31	6	29 377	50 mg	100% (NA)	0
an et al, 2005 [14]	2	37.0 ± 2.83 (35-39)	$8.3 \pm A (8.0-8.6)$	93 615 (587-186 643)	50 mg	0% (100%)	0
eow et al, 2004 [15]	6	32.2 ± 5.2 (27-41)	$6.5 \pm .9 (6.0-8.4)$	21 725 (16 628-47 752)	1 mg/kg	100% (NA)	0
urkovic et al, 2003 [16]	6	$39.4 \pm 3.8 (34-43)^{\dagger}$	$6.7 \pm 1.5 (5.0-9.0)$	20 895 (3823-92 880)	25 mg	66.7% (NA)	2
Godin et al, 1997 [17]	1	33	9	62 000	60 mg	100% (NA)	0
ai et al, 1995 [18]	1	27	7	5789	50 mg	0% (NA)	1

Cheung J Minim Invasive Gynecol. **2015** Jul-Aug;22(5):753-8. Peng PTher Clin Risk Manag. **2015** Jan 27;11:137-42.

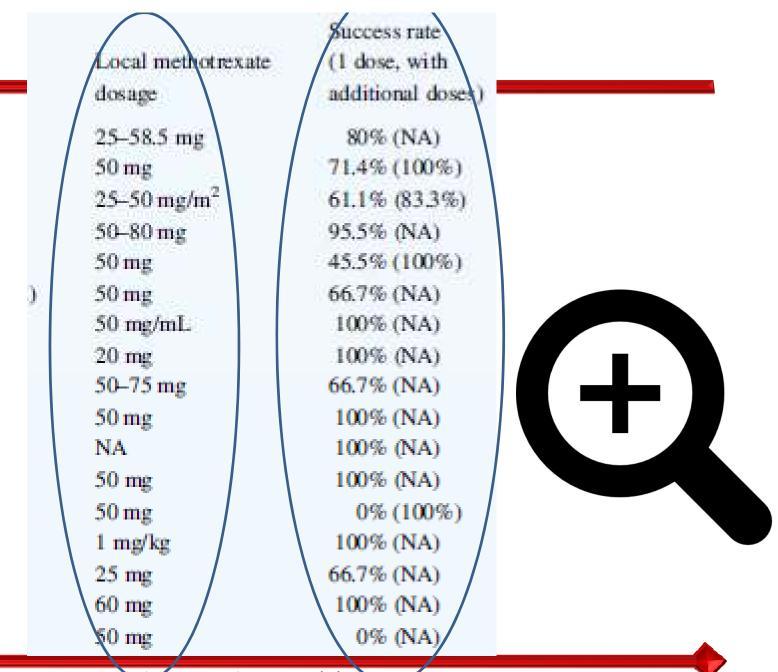

Cheung J Minim Invasive Gynecol. **2015** Jul-Aug;22(5):753-8. Peng PTher Clin Risk Manag. **2015** Jan 27;11:137-42.

Peng P, Gui T, Liu X, Chen W, Liu Z. Comparative efficacy and safety of local and systemic methotrexate injection in cesarean scar pregnancy.

Ther Clin Risk Manag. **2015** Jan 27;11:137-42.

Table 2 Clinical outcome of local injection and systemic administration of MTX

Clinical outcome	Local injection	Systemic administration			
Overall cure rate (%)	69.2%	67.3%			
Time for serum $\beta$ -hCG remission (days)	56 (24–92)	42 (21–69)			
Time for uterine mass disappearance (d)	53 (23-88)	40 (20–67)			
Hospitalization time (days)	12.4±6.1	10.9±7.0			
Hospitalization fee (RMB)	4,976.3±4,339.4	4,384.4±4,009.7			

Note: Data is presented as median with range and mean±SD.

Abbreviations: MTX, methotrexate; hCG, human chorionic gonadotropin.



#### Contraindications to Medical Therapy

Absolute contraindications

Breastfeeding

Overt or laboratory evidence of immunodeficiency

Alcoholism, alcoholic liver disease, or other chronic liver disease

Preexisting blood dyscrasias, such as bone marrow hypoplasia, leukopenia, thrombocytopenia, or significant anemia

Known sensitivity to methotrexate

Active pulmonary disease

Peptic ulcer disease

Hepatic, renal, or hematologic dysfunction

### **Side effects**

Nausea

Diarrhea

Leukopenia

Hepatic dysfunction

**Arthralgias** 

Leg swelling

- Preserving future fertility
- Slow resolution of the CSP
- •Variable success of systemic MTX (relative devascularized fibrous tissue surrounding the gestational sac and short half-life of MTX, which limits drug exposure when given systemically.)
- Persisting risk of uterine rupture and emorrhage



## **Suction Curettage**

**Suction curettage** as first line treatment in cases with cesarean scar pregnancy: feasibility and effectiveness in early pregnancy. Polat J Matern Fetal Neonatal Med. **2015** Apr 21:1-6.

- •Contraindicated in an unruptured CSP because it might result in rupture of the implanted gestation and massive hemorrhaging.
- •The trophoblastic tissue is outside the uterine cavity and thus unreachable by a curette
- •Foley balloon catheter to be inserted for tamponade because of persistent vaginal bleeding (84% success rate)

## Hysteroscopy

Curettage or operative hysteroscopy in the treatment of cesarean scar pregnancy.

Qjian Arch Gynecol Obstet. 2015 May 3.

- Visualization of implantation site
- •Separate gestational sac from myometrium under direct vision
- Loosened embryonic tissue removed by curettage
- Check bleeding and perform electrocoagulation.
- •Rapid return to normal b-hCG level (reduction in follow-up time, rapid return to fertility)

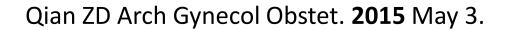

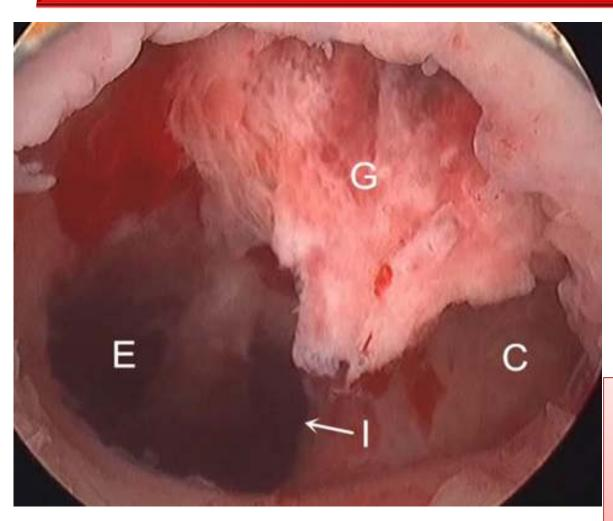

C cesarean scar
diverticulum
E endometrial cavity
G gestational Tissue
I internal os

- •Not suitable for an inexperienced surgeon (skillful at manipulating hysteroscopic instruments and familiar to prevent massive bleeding)
- Possible damage to bladder
- Possible uncontrollable bleeding
- •Facilities for immediate laparoscopy or laparotomy must be available



Table 2 Outcomes of two groups

Characteristic	D&C after UAE	HSC after UAE		
Total hospitalization time (days)	$7.97 \pm 2.49$	$7.61 \pm 3.81$		
Hospitalization time after surgery (days)	$479 \pm 2.09$	4.85 ± 3.93		
Estimated intraoperative blood loss [mL, median (range)]	20.00 (5.00–100.00)	20.00 (5)00–1500.00)		
Hospitalization cost [CNY, median (range)]	11,186.53 (8585.52–15,721.39)	12,576.01 (10,032.90-25,492.93)		
Decline of serum β-hCG the day after surgery (%)	$74.53 \pm 12.60$	<del>74.27 ±</del> 11.51		
Side effect rate $[n \ (\%)]$	1 (3.03)	4 (12.12)		
Success rate [n (%)]	33 (100.00)	30 (90.91)		
Hysterectomy rate $[n \ (\%)]$	0 (0)	1 (3.03)		
Time of bleeding after surgery [days, median (range)]	8.00 (3.00-60.00)	10.00 (2.00-60.00)		
Time of serum β-hCG resolution after surgery (days)	$30.15 \pm 9.55$	$34.18 \pm 14.12$		
Time of CSP mass disappearance [days, median (range)]	60.00 (14.00-92.00)	60.00 (0-91.00)		
Intrauterine pregnancy after CSP [n (%)]	3 (9.09)	3 (9.09)		

Preventive Uterine Artery embolization for all patients

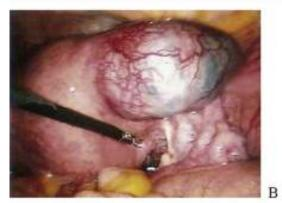

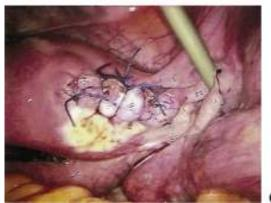

## Laparoscopy

- •Remove ectopic gestational tissue
- Repair the defect
- Rapid bhcg decrease
- Preserve uterine integrity
- Future fertility
- Exclude bladder involvment

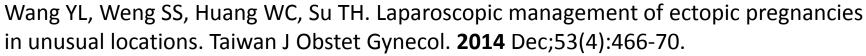

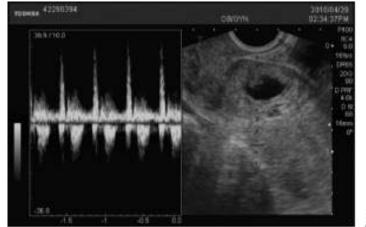

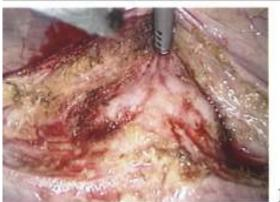

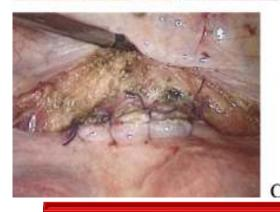

- Hemorrhaging remains a major concern
- Few literature reports
- Risks associated with laparoscopy and further adhesions
- Possible conversion to laparotomy

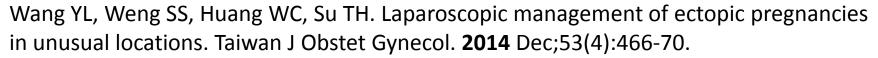

# HIFU (Hight Intensity Focused Ultrasound)

### Focused ultrasound

## Ultrasound imaging

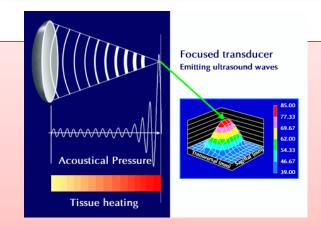

Acoustic lens concentrate multiple intersecting beams of ultrasound on a target in the body

Target can be 1x1.5mm or as large as 10x16mm in diameter.



# HIFU (Hight Intensity Focused Ultrasound)





## Biological Mechanisms and Disease Targets of Focused Ultrasound



	Disease	25																OUN
	CARDIN	PARKET AND THE PARKET			MELNES	NUMBER								ENCORPORAL MOMENTS				
Mechanisms	1	11	1	1	1	1	1	11	1	11	1	Ü	11	1		Ì	1	11
BISSUE DESTRUCTION																		
Thurntal Abhattan						18.3	18			20	0.00		389					
Mechanical Destruction		٠												*/				
DHAGDIOWINY																		
Sanoposition																		
Increased Vancular																		
Permeability  Local Hypertherms														•				
Drug Delivery Vehicles																		
Vesselbtion	1.5				- 50							1.5		*				
(Marie 1997)														*				
Name and the same																		
OTHER MECHANISMS																		
Visicondriction																		
Chemotherapy Sensitization														•				
Restation Sensoration																		
Neuromodulation											1141	- 4						
Immunomodulation																		
Cottyse																		
Sonodynama Therapy																		
Wood Vessel Occlasion/ Congulation				(*)														**
Amphification of Cancer Biomarkets														*				
Stem Cell Harning												-						

#### Non-thermal cavitation

Mechanical process of vaporization of tissue water which leads to rapidly expanding microbubble production that subsequently collapse and release shock waves and high-speed liquid jets which are associated with extremely high pressures and temperatures.

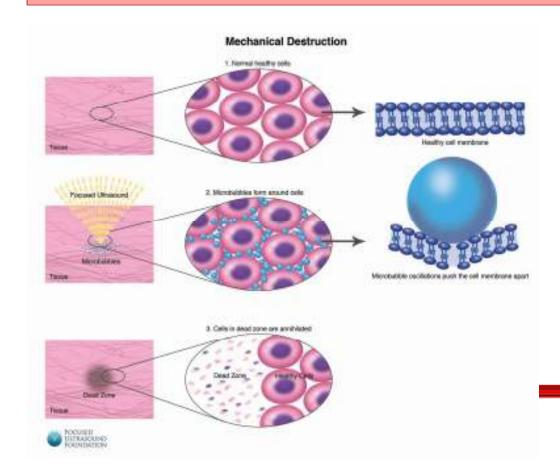





#### Thermal effects

Absorption of acoustic energy in tissues from viscous shearing and relaxation mechanisms.

Target spot reaches temperature greater than 55°C, denaturation and coagulative necrosis of the cells occurs, leading to cell death.

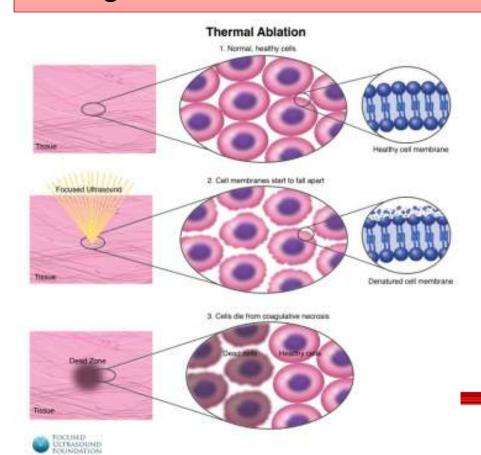





## Accelerating the Development and Adoption of Focused Ultrasound





















#### **APPROVALS**

Europe: CE

China: SFDA

Korea: KFDA

Russian Federation approval

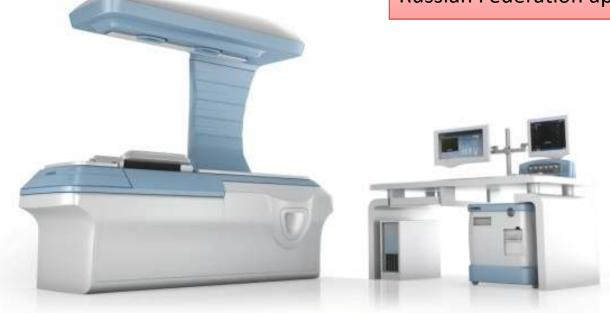





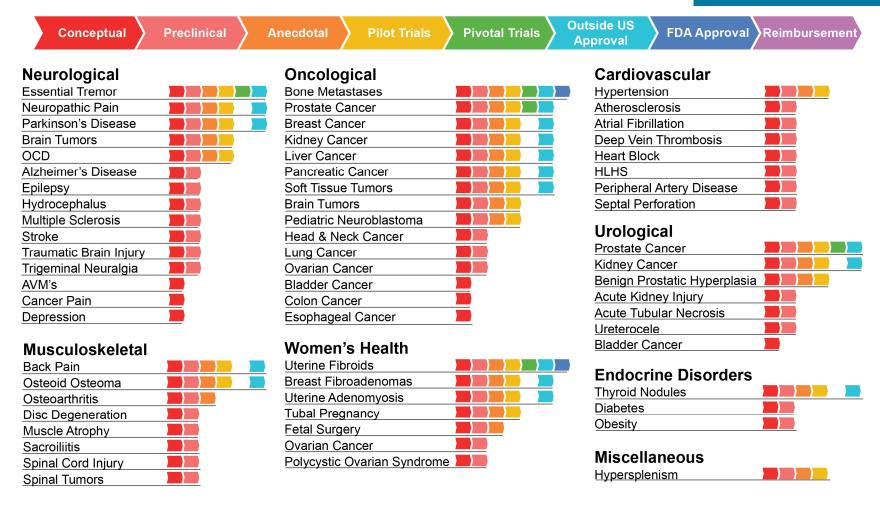



#### Women's Health



TECHNICAL REPORT

Efficacy of extracorporeal ultrasound-guided high intensity focused ultrasound: An evaluation based on controlled trials in China

Jun Luo1, Xueyi Ren2 & Tinghe Yu3

<sup>1</sup>Hospital of Stomatology, Chongqing Medical University, Chongqing, <sup>2</sup>Chongqing Institute for Food and Drug Control, Chongqing, and <sup>3</sup>Key Medical Laboratory of Obstetrics and Gynecology, The Second Affiliated Hospital, Chongqing Medical University, Chongqing, China

Magnetic Resonance-Guided Focused Ultrasound Myomectomy: Safety, Efficacy, Subsequent Fertility and Quality-of-Life Improvements, A Systematic Review Could Vessel Ablation by Magnetic Resonance-Guided Focused Ultrasound Represent a Next Future Gynecological Fertility-Sparing Approach to Fibroids? 2014, Vol. 21(1) 11

© The Author(s) 21
Reprints and permi
sagepub.com/journs
DOI: 10.1177/1553
sri.sagepub.com

Salvatore Gizzo, MD<sup>1</sup>, Emanuele Ancona, MD<sup>1</sup>, Omar Anis, MD<sup>1</sup>, Carlo Saccardi, MD, PhD<sup>1</sup>, Tito Silvio Patrelli, MD<sup>2</sup>, Donato D'Antona, MD<sup>1</sup> and Giovanni Battista Nardelli, MD<sup>1</sup>

Salvatore Gizzo, MD<sup>1</sup>, Carlo Saccardi, MD, PhD<sup>1</sup>, Tito Silvio Patrelli, MD<sup>2</sup>, Emanuele Ancona, MD<sup>1</sup>, Marco Noventa, MD<sup>1</sup>, Simone Fagherazzi, MD<sup>1</sup>, Bruno Mozzanega, MD<sup>1</sup>, Donato D'Antona, MD<sup>1</sup>, and Giovanni Battista Nardelli, MD<sup>1</sup>

High-intensity focused ultrasound combined with suction curettage for the treatment of cesarean scar pregnancy.

Zhu X et al. Medicine (Baltimore). 2015 May;94(18):e854. Impact Factor:5.723

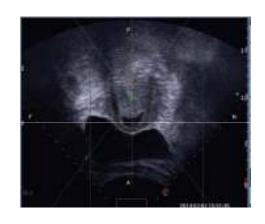

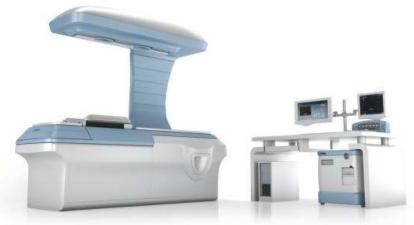

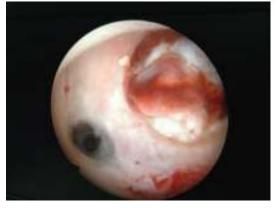



No. of patients	53	
Age, y	$31.8 \pm 4.8$	
	(range, 22-44)	
Low-segment cesarean delivery, n		
1	37	
2	16	
Previous caesarean pregnancies, n		
1	48	
2	5	1
Interval time from the last CS, mo	48 (4-218)	Inclusion
Gestational age, d	$(47.7 \pm 5.0)$	Gestational
	(37-56)	age <8 weeks
Subjective symptoms, n		
Painless vaginal bleeding	22	
Abdominal pain	1	
Vaginal bleeding and abdominal pain	10	Exclusion
No subjective symptoms, n	20	•Pelvic
Serum β-hCG, mIU/mL	36645	inflammatory
	(207.7 - 108257)	•Diseases
Largest diameter of the sac/mass, mm	37 (13-60)	•Previous
Fetal heart activity detected, n	19	treatment for
Thickness of the intervening	$3.7 \pm 2.0$	CSP
		J

(1-9)

myometrium, mm

HIFU	
Median total treatment time, min	73 (range, 13-160)
Median sonication time, s	600 (range, 100-1538)
Sessions of HIFU ablation	1
Hysteroscopy	
Depth of the uterus, cm	$10.0 \pm 1.5$ (range, 8–14)
Median blood loss, mL	(20 )range, 10-400)
Follow up	
Ultrasound result 1 month later	
No pregnancy tissue retained	49
Pregnancy tissue retained*	4
Median duration of vaginal	15 (range, 2-40)
bleeding after HIFU, days	
Normal menstrual recovery, days	$33.2 \pm 8.1 \ (17-60)$
Time for β-hCG reduction to an	$27.6 \pm 6.4 \ (10-40)$
normal level, days	
는 마약 및 유대를 가지는 기능이 되면 내용하다 하지 않는 경우를 가지하는 계속 TRA 하는 것은 모든	A STATE OF THE STA

 $7.8 \pm 1.5 (5-11)$ 

Suction curettage under hysteroscopic guidance 2.9 days after HIFU ablation.

Time of hospital stay, days

TABLE 3. Incidence Rate of Adverse Effects or Complications After HIFU Treatment (n = 53)

SIR Class	Description	No. (%)	Complications	No. (%)
A	No therapy, no consequences	7 (13.2)	Lower abdominal pain Vomiting	6 (11.3) 1 (1.9)
В	Nominal therapy, observation, no consequences	0		3 110
C	Required therapy, minor hospitalization (<48 h)	0		
D	Major therapy, unplanned increase in level of care, prolonged hospitalization (≥48 h)	0		
E	Permanent adverse sequelae	0		
F	Death	0		

HIFU = high-intensity focused ultrasound, SIR = Society of Interventional Radiology.

These adverse effects can be explained by uterus contraction after HIFU.

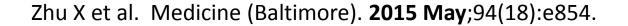

Xiao J. Cesarean scar pregnancy: noninvasive and effective treatment with high-intensity focused ultrasound.

Xiao J. Am J Obstet Gynecol. 2014 Oct;211(4):356.e1-7 Impact Factor of **3.973** 

OBJECTIVE: The aim of this preliminary study was to investigate whether ultrasound-guided high-intensity focused ultrasound (HIFU) can play a role in treating cesarean scar pregnancy (CSP).

STUDY DESIGN: Between November 2011 and December 2012, **16 patients** with CSP were treated with ultrasound-guided HIFU ablation. Successful treatment was defined as disappearance of CSP mass, undetectable serum beta human chorionic gonadotropin, and **no serious complications such as severe bleeding, uterine rupture, or hysterectomy.** 

RESULTS: All patients were successfully treated in the outpatient department and none required readmission. After 2-5 treatment sessions, the mean time for achieving undetectable serum beta human chorionic gonadotropin was  $\mathbf{4.94 \pm 2.32}$  weeks, and the mean time for CSP mass disappearance was  $6.69 \pm 3.36$  weeks. Three patients experienced moderate abdominal pain that subsided in 1-2 days, and nine patients experienced mild vaginal bleeding (<30 mL) that resolved within 2-3 days. All 16 patients had recovered their normal menstruation function at follow-up. CONCLUSION: These preliminary results suggest that ultrasound-guided HIFU ablation is a noninvasive, feasible, and effective method for the treatment of CSP.

- •HIFU ablation could be used to kill CSP tissues and destroy small blood vessels around the CSP.
- •HIFU may help reduce the blood loss during the procedure of suction curettage under hysteroscopic guidance.
- •Removing cardiac activity there is no longer growth of the CSP
- •Thermal effect of HIFU can destroy the pregnancy tissue by damaging the microvascular system within the tissue



